Opinion Article Med Case Rep J; Vol: 1; Issue 1



Medical Case Reports Journal

Available Online: http://mcrj.edwiserinternational.com

The Breastfeeding Dilemma: Misdiagnosed TOTS or Just Ignoring their Existence?

Lawrence A Kotlow*

Pediatric Dentist, 340 Fuller Road, Albany, New York 12203, USA

Article info

Received 20 February 2018 Revised 12 March 2018 Published 19 March 2018

*Corresponding author: Lawrence A Kotlow, Pediatric Dentist, 340 Fuller Road, Albany, New York 12203, USA; E-mail: kiddsteeth@aol.com, website kiddsteeth.com

Abstract

Parents have great expectations for motherhood. Unfortunately for many mothers, breastfeeding becomes a toe-curling, painful experience because of poor or missed diagnosis of tethered oral tissues also known as TOTS. The majority of TOTS are primarily a combination of tongue-ties, medically known as ankyloglossia, and upper lip-ties. There are many unfortunate barriers for mothers receiving good sound advice and a diagnosis of tongue-ties and lip-ties as the cause of their maternal and infant breastfeeding difficulties. Scientific plausibility can and often should be substituted for the concept of evidence-based knowledge when we look at the accumulated experience, education, and clinical skills of many practitioners who have been revising infants TOTs for years with great success. Revision of these tethered tissues is not just for breastfeeding but the tethered tongue can also affect many other body functions and systems.

Keywords: Breastfeeding; Anesthesia; Aerophagia; Sleep apnea; Cognitive impairment.

Opinion Article

Parents have great expectations for motherhood. Unfortunately for many mothers, breastfeeding becomes a toe-curling, painful experience because of poor or missed diagnosis of tethered oral tissues. These TOTs are usually a combination of tongue-ties, medically known as ankyloglossia and upper lip-ties. They benefit breastfeeding by the release of the maxillary lip-tie and in some instances upper buccal restrictive frenum attachments which prevent the infant from achieving a good latch onto the mother's areola [1-3].

For nine long months parents eagerly anticipated the birth of their child. The day finally arrives and immediately after the baby is born, the newborn infant is placed on a mother's chest and the mother-infant bond is supposed to begin, but something seems wrong. As the infant attempts to latch onto the mother's breast, it hurts, something is not right (Figures 1-3).

While still in the hospital, the family asks to see a lactation consultant and speak to her to doctor. As a

mother, parents know something is wrong, but all the available support systems are dismissing parental concerns as those of a new mother.

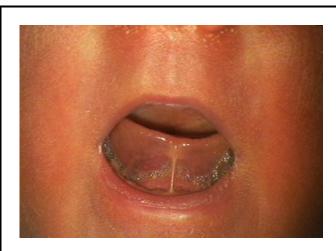

Figure 1: Class IV lingual tie.

Citation: Kotlow LA. The Breastfeeding Dilemma: Misdiagnosed TOTS or Just Ignoring their Existence? Med Case Rep J 2018; 1: 102.

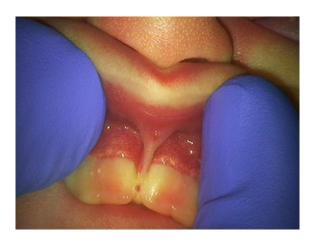

Figure 2: Class 3 maxillary lip-tie.

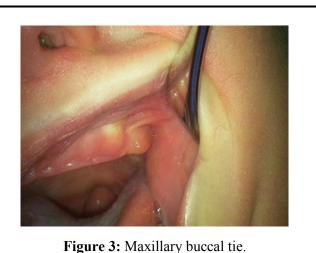

There are many unfortunate barriers for mothers getting good sound advice and a diagnosis of tongue-ties and lip-ties as the cause of their maternal and infant breastfeeding difficulties [4] (Figures 4,5).

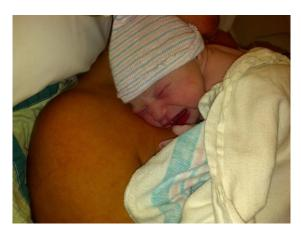

Figure 4: Newborn infant resting on mother's chest immediately after birth.

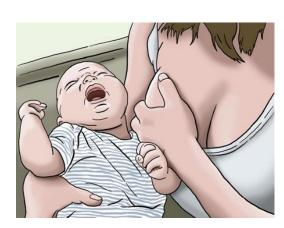

Figure 5: Mother and infant dyad having painful breastfeeding experience.

Do No Harm



Figure 6: Hippocratic oath.

The first problem and one of the most difficult, is changing old medical concepts believing that doing no treatment is better than doing any surgical treatment. Often the medical Hippocratic Oath of "doing no harm", is misrepresented as just watching and waiting (Figure 6). The concept of medically necessary care is the first hurdle we need to jump over.

As defined by the American Academy of Pediatric Dentistry in their guidelines, medically necessary care (MNC) is the reasonable and appropriate diagnostic, preventive treatment services and follow-up care as determined by qualified, appropriate health-care providers in treating any condition, including a disease, an injury, or a congenital or developmental malformation [5]. In addition, it states that medically necessary care includes all supportive health-care services that, in the judgment of the attending dentist, are necessary for the provision of optimal quality therapeutic and preventive oral care.

Citation: Kotlow LA. The Breastfeeding Dilemma: Misdiagnosed TOTS or Just Ignoring their Existence? Med Case Rep J 2018; 1: 102.

Thus, we can reasonably say that revising the lip and tongue-ties in infants with symptoms of breastfeeding difficulties meets the requirement of a congenital or developmental malformation requiring a therapeutic and preventive intervention for optimal oral care.

The second significant barrier to treatment is the medical community's reluctance to understand the idea of evidence-based knowledge and how it can be assimilated into the concept of scientific plausibility. Scientific plausibility can and often should be substituted for the concept of evidence-based knowledge when we look at the accumulated experience, education, and clinical skills of many practitioners who have been revising infants TOTs for years with great success.

Modern medicine has not been able to decide where breastfeeding problems should be addressed. Since breasts are partially where the problems are observed, is it the OB/GYN physician who should be treating the problem? Or since it is the infant who presents with the problems and indeed is the real source of the problem, does the pediatrician or family practice physician assume the responsibility? All too often neither is equipped to do so. The result is that mothers continue to suffer and nothing really changes.

The Breastfeeding Team

In an ideal world, we should have a "breastfeeding team". The breastfeeding team would consist of the delivery room nurse or midwife for home births, followed by the pediatrician or family practice physician, the IBCLC, often a body worker such as an infant chiropractor or cranial-sacral therapist and the pediatric or family practice dentist. A simple finger sweep across the floor of the mouth can help indicate if breastfeeding is going to be problematical or be a wonderful beginning. This can be performed by a trained nurse in the delivery room, in the nursery or at the mother's bedside.

The Quick Snip

The first option for treatment if and when TOTs are diagnosed, which I recommend to avoid if at all possible, is the so-called "quick snip". This is when any physician takes a pair of scissors and releases a few millimeters of tissue under the tongue. In almost all instances, this is an incomplete, insufficient, and inadequate release of the tissue (Figure 7). In addition, this person will rarely examine, evaluate, or even recognize the need to revise or release the upper lip-tie. Resolution of the symptoms is delayed and mothers still need to see someone for further treatment.

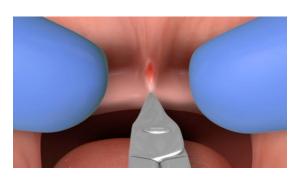

Figure 7: Incomplete partial scissors revision of upper lip-tie.

Medical Referral

The next option is often a referral from the primary care physician to an ear, nose, and throat specialist (ENT) physician. Usually the same procedure occurs: a quick snip with a pair of scissors and an assurance to you that the upper lip has no effect on achieving a good latch. If the ENT agrees that these tissues need to be released or revised, he or she often suggests waiting until the infant is older and/or then doing the procedure in an operating room under a general anesthetic. This option doesn't address the immediate problems and will often lead to premature weaning to the bottle, but with the infant's symptoms remaining. Placing an infant under general anesthesia at this age is neither recommended nor necessary when other options are far safer and less invasive.

The Laser Option

I recommend seeking someone trained and educated in the use of surgical soft-tissue dental lasers [6]. Laser revisions are quick, safe, and easily completed in a few minutes in a dental office or the office of a physician who is trained in laser surgery (Figures 8,9).

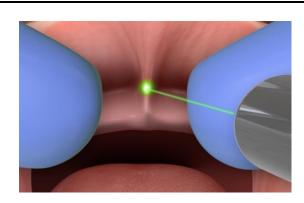

Figure 8: Carbon dioxide (9300 nm) laser revision upper lip tie.

Citation: Kotlow LA. The Breastfeeding Dilemma: Misdiagnosed TOTS or Just Ignoring their Existence? Med Case Rep J 2018; 1: 102.

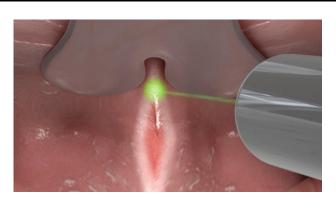

Figure 9: Carbon dioxide (9300 nm) laser revision lingual revision.

It's not Just Breastfeeding Affected By TOTS

1. Air induced reflux:

While it may be true that symptoms of (GER) will eventually resolve as the infant gets older, advising parents to just wait it out and have their infants continue to have pain, cry, act fussy, and remain uncomfortable from three to twelve months is not comforting for parents [7,8].

When an infant is found to be swallowing large amounts of air into the stomach, a condition known as aerophagia or air-induced reflux, can force the stomach's content upward, which is then followed by regurgitation or even projectile vomiting of the contents

2. Dental decay:

On the upper front teeth, as teeth erupt, [9]a differential diagnosis with nursing mothers indicated that these infants were receiving nutrition entirely from breast milk and that thee infants were sleeping with the mother and engaging in at-will night time breastfeeding among with significant upper lip-tie (Figure 10).

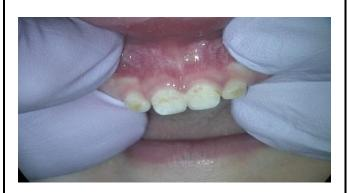

Figure 10: Facial decay resulting from at-willbreastfeeding during the night.

3. Infant sleep apnea:

It can be a significant concern and may be caused when an infant's tongue is tethered and the tongue's resting position ends up in the in the infant's airway. This is often why an infant begins to gag whenever you place something such as a breast, a pacifier or a bottle into the infant's mouth. In effect the tongue is blocking the infant's airway (Figure 11).

Obstructive sleep apnea (OSA) in infants should be a significant concern for both the parents and health-care professionals [10]. The results of OSA may express themselves as cognitive impairment, attention and hyperactivity disorders, poor academic achievement, disruptive behaviour in school and cardiovascular and metabolic complications.

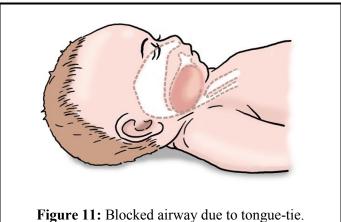

4. Mother's symptoms attributed to TOTS:

- Thrush
- Mastitis
- Blocked ducts
- Postpartum depression
- Bleeding, painful and cracked nipples
- Reduced milk reduction [11].

Infants and mothers experiencing difficulties with breastfeeding, primarily due to an ineffective or poor latch, experience many symptoms. Breastfeeding is usually expressed as involving two individuals, the mother and the infant (dyad), and if either one of these individuals suffer symptoms related to an infant's latch, however when these two are affected, the father also becomes part of the equation, so in effect it is a breastfeeding triad. Revising TOTS will usually improve the breastfeeding experience and reduce or eliminate most symptoms.

Citation: Kotlow LA. The Breastfeeding Dilemma: Misdiagnosed TOTS or Just Ignoring their Existence? Med Case Rep J 2018; 1: 102.

Conflict of Interest

None declared.

Funding

None declared.

Dr.Kotlow is a beta tester for Convergent Dental,teaches and is on the dental advisory board of Convergent. He is a small investor in the company. He receives honorarium and/or supplies for his expertise.

References

- 1. Fitz-Desorgher R. All tied up: Tongue tie and its implications for breastfeeding. Pract Midwife 2003; 6: 20-22.
- 2. Garbin CP, Sakalidis VS, Chadwick LM, et al. Evidence of improved milk intake after frenotomy: A case report. Pediatrics 2013; 132: e1413-1417.
- 3. Kotlow L. SOS 4 TOTs. The Troy Bookmakers, Troy, NY, 2016.
- Brignardello-Petersen R, Carrasco-Labra A, Glick M, et al. A practical approach to evidence-based dentistry: Understanding and applying the principles of EBD. J Am Dent Assoc 2014; 145: 1105-1107.
- 5. American Academy of Pediatric Dentistry Guidelines 2017

- 6. Kotlow L. Diagnosis and treatment of ankyloglossia and tied maxillary fraenum in infants using Er:YAG and 1064 diode lasers. Eur Arch Paediatr Dent 2011; 12: 106-112.
- 7. Kotlow L. Infant reflux and aerophagia associated with the maxillary lip-tie and ankyloglossia (tongue-tie). Clin Lact 2011; 2: 4.
- 8. Siegel S. Aerophagia induced reflux in breastfeeding infants with ankyloglossia and shortened maxillary labial frenula (tongue and lip tie). Int J Clin Pediatr North Am 2016.
- Kotlow LA. The influence of the maxillary frenum on the development and pattern of dental caries on anterior teeth in breastfeeding infants: Prevention, diagnosis, and treatment. J Hum Lact 2010; 26: 304-308
- 10. Gozal D. Obstructive sleep apnea in children: Implications for the developing central nervous system seminars in pediatric neurology. 2008; 15: 100-106.
- 11. Dollberg S, Botzer E, Grunis E, et al. Immediate nipple pain relief after frenotomy in breast-fed infants with ankyloglossia: A randomized, prospective study. J Pediatr Surg 2006; 41: 1598-1600.

This manuscript was peer-reviewed Mode of Review: Single-blinded

Academic Editor: Dr. Ibrahim Anwar Ahmed Abdelazim

Copyright: ©2018 Kotlow LA. This article is distributed under the terms of the Creative Commons Attribution 4.0 International License (http://creativecommons.org/licenses/by/4.0/), which permits unrestricted use, distribution, and reproduction in any medium, provided you give appropriate credit to the original author(s) and the source, provide a link to the Creative Commons license, and indicate if changes were made.